SURFACE ANATOMY OF THE HUMAN BODY, FRONT



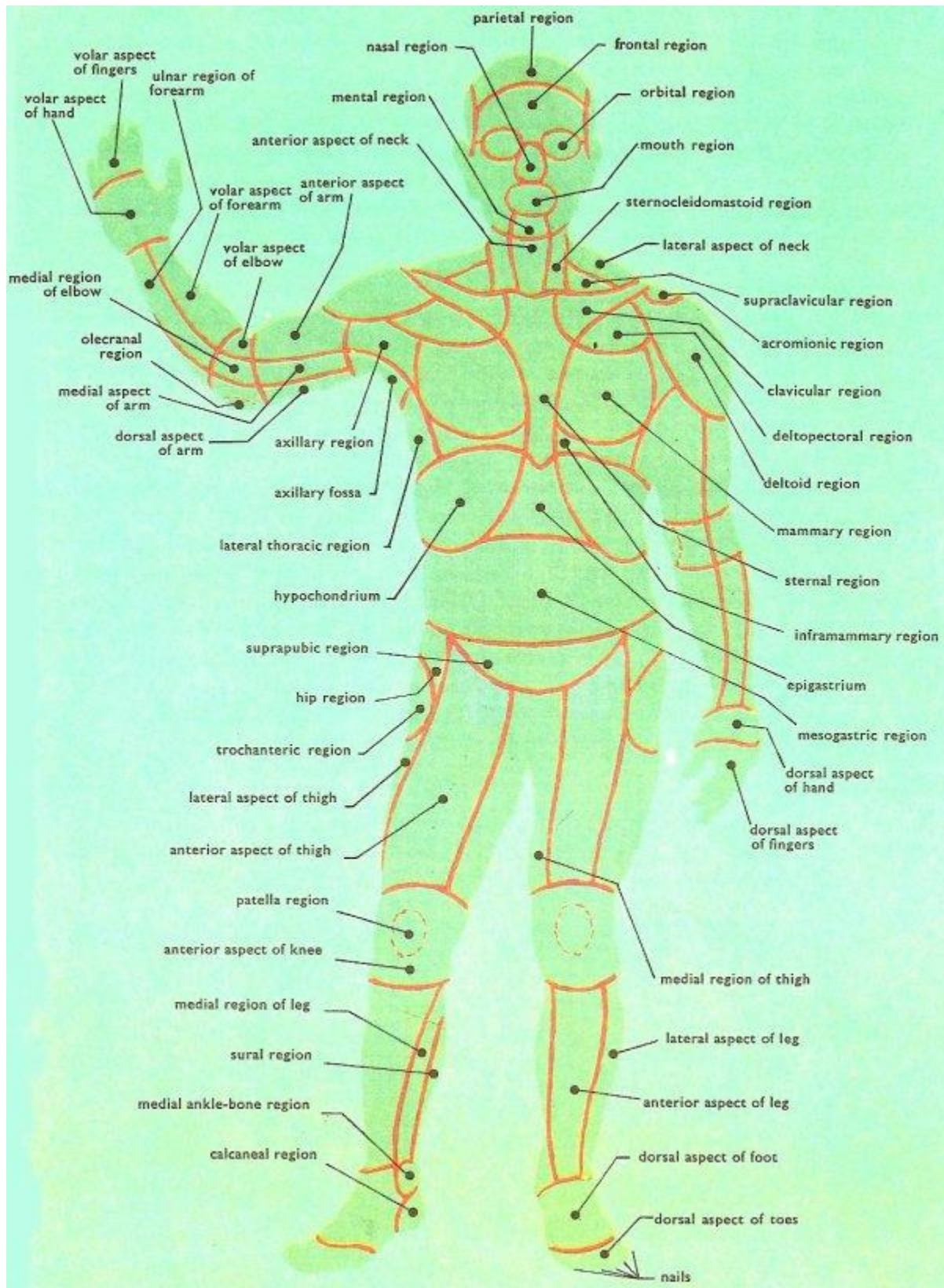

SUPERFICIAL DISSECTION OF THE BACK OF THE NECK



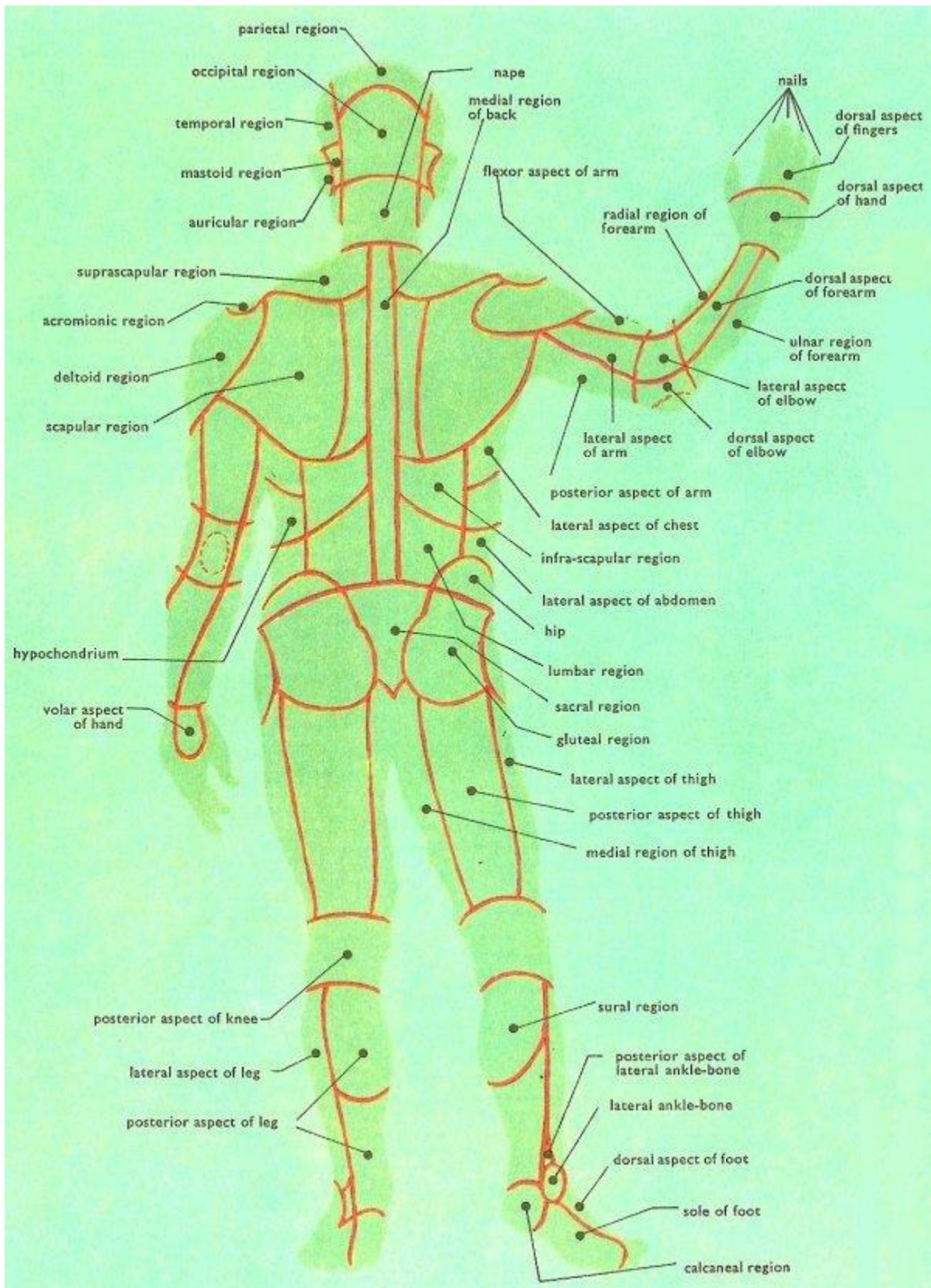

SURFACE ANATOMY OF THE HEAD AND NECK

